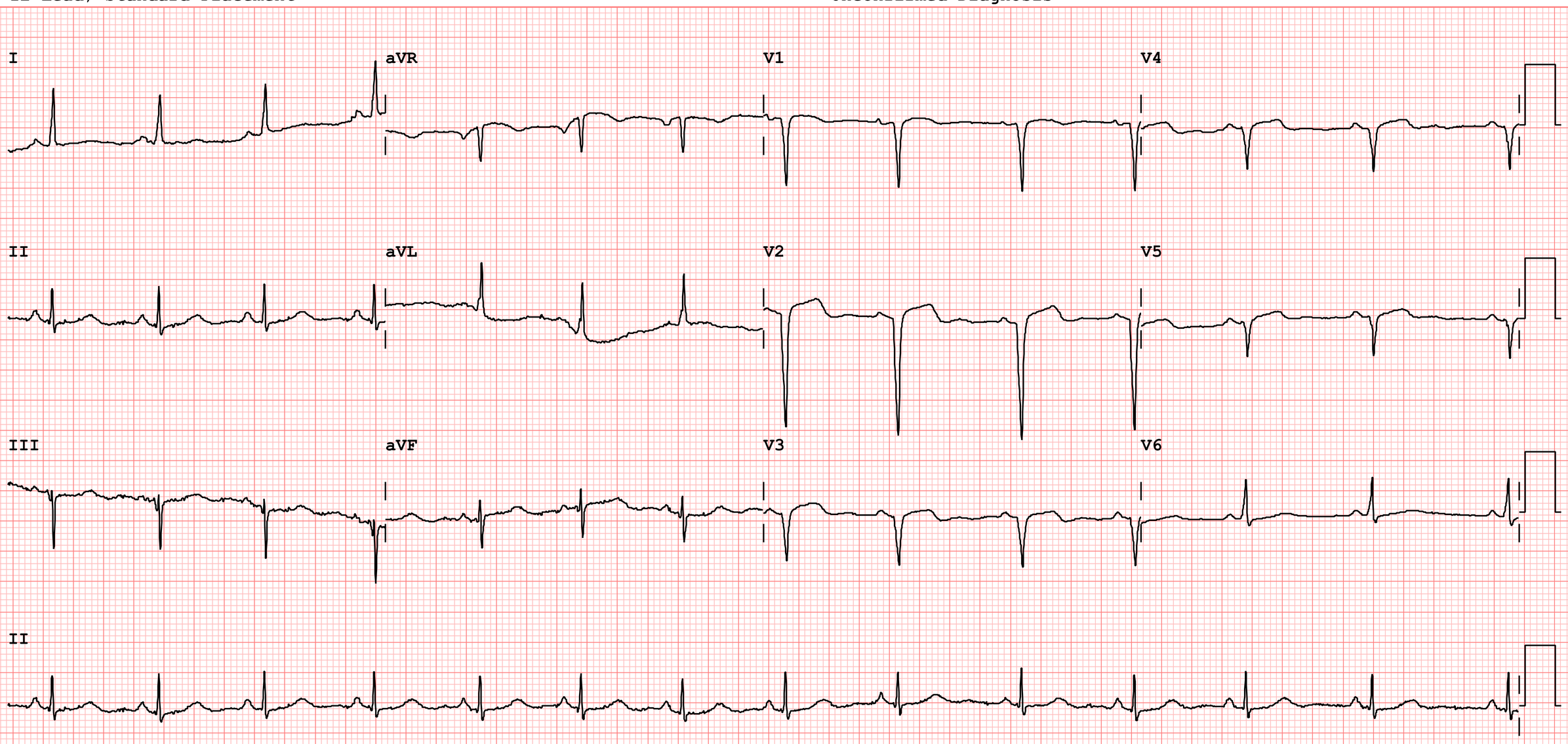
PULDINDI NEELIMA 17/03/2021 18:42:33

35 Years Female SRINIVASA HEART CENTRE,HNK,WGL.

Rate	83	. SINUS RHYTHM	normal P axis, V-rate 50- 99
RR	723	. BORDERLINE SHORT PR INTERVAL	PR int <120mS
PR	116	. BORDERLINE LEFT AXIS DEVIATION	QRS axis (-15,-29)
QRSD	81	. PROBABLE ANTEROSEPTAL INFARCT, RECENT	Q, ST>0.15mV, T neg, V1-V2
QT	327	. BASELINE WANDER IN LEAD(S) I,III,aVL	
QTcB	385		
QTcF	364		
--AXIS--			
P	28		
QRS	-18		
T	56		

- ABNORMAL ECG -

12 Lead; Standard Placement Unconfirmed Diagnosis



Device: Speed: 25 mm/sec Limb: 10 mm/mV Chest: 10.0 mm/mV F 60~ 0.15-150 Hz 100B CL P?